

Laparoscopic resection of retroperitoneal bronchogenic cyst clinically presenting like adrenal cyst

Mahmut Başoğlu¹, Kağan Karabulut¹, Gökhan Selçuk Özbalcı¹, Nihal Aykun¹, İlkay Çamlıdağ², Bahadır Bülent Güngör¹, Mehmet Kefeli³

- ¹ Department of General Surgery, Ondokuz Mayıs University School of Medicine, Samsun, Turkey
- ² Department of General Radiology, Ondokuz Mayıs University School of Medicine, Samsun, Turkey
- ³ Department of Pathology, Ondokuz Mayıs University School of Medicine, Samsun, Turkey

ABSTRACT

Bronchogenic cyst that is localized to retroperitoneum is a rare clinical entity. It is a congenital malformation generally occuring in the posterior mediastinum due to abnormal development of the foregut. We report the case of a retroperitoneal cyst presented like left adrenal cyst. A 38 years old female was presented with left upper abdominal pain. Endocrinologic evaluation was done and no adrenal hormonal secretion was detected. The cyst was removed laparoscopically. It was confirmed in pathologic examination as a bronchogenic cyst. Bronchogenic cysts should be considered in the differential diagnosis of retroperitonal cysts. Laparoscopic resection of retroperitoneal cysts results in better outcome.

Keywords: Retroperitoneal cystic mass, bronchogenic cyst, adrenal, laparoscopic

INTRODUCTION

Bronchogenic cysts are rare clinical malformations due to the abnormal development of the primitive foregut between the third and seventh weeks of embryonic life. They are generally localized in the posterior mediastinum because of abnormalities resulting from embryological budding of the bronchial tree. They are rarely localized in the abdomen or in the retroperitoneum (1-3). Bronchogenic cysts are usually asymptomatic unless they are infected or are enlarged enough to compress a nearby organ. Symptoms are variable, related to the location and the diameter of the cyst (3-5). In most cases, retroperitoneal bronchogenic cysts occur on the corpus of the pancreas or left adrenal gland (6).

In this case, we report a laparoscopic total resection of an incidental bronchogenic cyst that looked like a cyst of the left adrenal gland.

CASE REPORT

A 38-year-old female who had no significant past medical history was admitted with left upper abdominal pain. A complete blood count, serum liver function tests, amylase and lipase were within normal limits. There was no history of palpitation, sweating, hypertension, or exhaustion. All the secretory hormone levels of the adrenal gland were normal. Also, plasma and urine catecholamine metanephrine concentrations and the aldosterone/renin ratio were normal. CEA and CA 19-9 were not elevated. Abdominal MRI axial turbo spin-echo T2-weighted (a) and T1-weighted (b) images revealed a $63 \times 25 \times 55$ mm well-defined, ovoid, heterogenous lesion with hyperintense components (arrows) in the left suprarenal region elevating the crus (Figure 1).

To confirm the diagnosis and to document the risk of malignant transformation, the cyst was removed laparoscopically. The operation was performed in the left lateral decubitus position. Intraoperatively, the mass lesion was associated with the left adrenal gland and diaphragm, It was 60 x 80 mm in diameter. The mass included mucous and fluid as in an abscess. The patient was discharged on the fourth postoperative day.

Cite this article as: Başoğlu M, Karabulut K, Özbalcı GS, Aykun N, Çamlıdağ İ, Güngör BB, et al. Laparoscopic resection of retroperitoneal bronchogenic cyst clinically presenting like adrenal cyst. Turk J Surg 2022; 38 (2): 211-213.

Corresponding Author Mahmut Başoğlu

 $\textbf{E-mail:} \ mbasoglu@hotmail.com$

Received: 04.11.2017 Accepted: 29.01.2018

Available Online Date: 29.06.2022

© Copyright 2022 by Turkish Surgical Society Available online at

DOI: 10.47717/turkjsurg.2022.4033

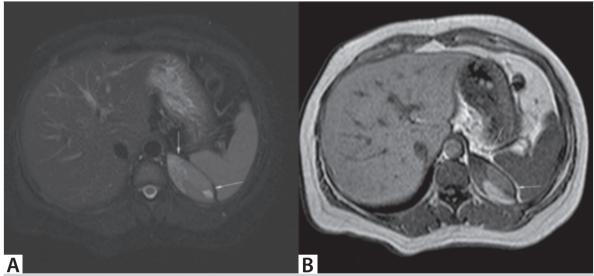

Figure 1. Axial turbo spin-echo T2-weighted **A.** and T1-weighted **B.** images reveal a well-defined, ovoid, heterogenous lesion with hyperintense components (arrows) in the left suprarenal region abutting the diaphragmatic crus.

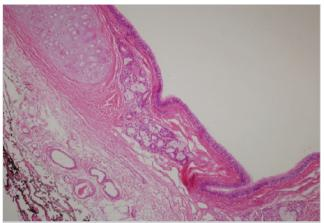

Figure 2. Cartilagenous tissue and mucous glands in the cyst wall which is laid down with the pseudostratified ciliary epithelium of the respiratory system (H&E, x100).

Pathological examination supported the diagnosis of a bronchogenic cyst. There was no malignant transformation. The examination also revealed cartilage tissue and a mucous gland under the cyst wall (Figure 2).

DISCUSSION

Bronchogenic cysts are the malformations that occur due to the abnormal development of the embryologic foregut in the early period. Their pathogenesis is not fully clear (3,7).

Most of the time, these cysts are localized in the posterior of the carina or are embedded in the pulmonary parenchyma. If total separation occurs during abnormal budding, a cyst may migrate to a different location. The cysts migrate particularly to the subcutaneous tissue around the sternum, shoulder, neck, pericardium, and diaphragm. But retroperitoneal location is extremely rare, at 0.03% (1,2,6,8,9).

Generally, a bronchogenic cyst is asymptomatic and is discovered incidentally. But sometimes back pain and epigastric pain can occur. A cyst can lead to secondary complications; its diameter is under 5 cm normally, but sometimes it can lead to infection, acute hemorrhage, perforation, and the compression of other organs (1,2,6,7,10). Our patient was suffering from left abdominal pain.

Histologically, bronchogenic cysts are well defined, because they contain ciliary respiratory epithelium, mucinous glands, and well differentiated cartilage (3,6). A pancreatic pseudocyst, adrenal cyst, cystic lymphangioma, and cystic teratoma should be considered in the differential diagnosis of retroperitoneal bronchogenic cysts (2). In our case, the decision of surgery is taken because of diagnosis of the adrenal cyst. Retroperitoneal bronchogenic cyst can take wrong diagnosis, as in this case.

Endocrinologic evaluation must be done for the cases in which the bronchogenic cyst is adherent to the adrenal gland or is localized in it. But this study may not be helpful for the diagnosis (3).

Surgery is recommended to make the diagnosis certain, reduce the symptoms, prevent infection, and document the risk of malignant transformation (11,12). An operation can be performed by an experienced laparoscopic surgeon. The laparoscopic approach results in less postoperative pain, a shorter hospital stay, and less cost. Postoperative outcomes are reliable and no complications have been reported (1,7). We did the laparoscopic excision successfully in our patient and there have been no postoperative complications.

CONCLUSION

A retroperitoneal bronchogenic cyst is a rare clinical entity. For retroperitoneal cysts, a differential diagnosis must be considered. It is difficult to make a preoperative diagnosis, so surgery is recommended to confirm the diagnosis. Laparoscopic surgery can be performed by an experienced surgeon, and postoperative outcomes are reliable.

Peer-review: Externally peer-reviewed.

Author Contributions: Concept - All of authors; Design - All of authors; Supervision - All of authors; Materials - All of authors; Data Collection and/or Processing - All of authors; Literature Search - All of authors; Writing Manuscript - All of authors; Critical Reviews - All of authors.

Conflict of Interest: The authors have no conflicts of interest to declare.

Financial Disclosure: The authors declared that this study has received no financial support.

REFERENCES

- Dong B, Zhou H, Zhang J, Wang Y, Fu Y. Diagnosis and treatment of retroperitoneal bronchogenic cysts: a case report. Oncol Lett 2014 :7(6): 2157-9.
- Castro R, Oliveira MI, Fernandes T, Madureira AJ. Retroperitoneal bronchogenic cyst: MRI findings. Case Rep Radiol 2013; 2013:853795

- Runge T, Blank A, Schäfer SC, Candinas D, Gloor B, Angst E. A retroperitoneal bronchogenic cyst mimicking a pancreatic or adrenal mass. Case Rep Gastroenterol 2013 5; 7(3): 428-32.
- Murakami R, Machida M, Kobayashi Y, Ogura J, Ichikawa T, Kumazaki T. Retroperitoneal bronchogenic cyst: CT and MR imaging. Abdom Imaging 2000; 25(4): 444-7.
- Doggett RS, Carty SE, Clarke MR. Retroperitoneal bronchogenic cyst masquerading clinically and radiologically as a phaeochromocytoma. Virchows Arch 1997; 431(1): 73-6
- Mirsadeghi A, Farrokhi F, Fazli Shahri A, Gholipour B. Retroperitoneal bronchogenic cyst: a case report. Med J Islam Repub Iran. 2014 13;
- Cao DH, Zheng S, Lv X, Yin R, Liu LR, Yang L, et al. Multilocular bronchogenic cyst of the bilateral adrenal: report of a rare case and review of literature. Int J Clin Exp Pathol 2014 15; 7(6): 3418-22.
- Parray FQ, Sherwani AY, Dangroo SA, Bisati RA, Malik NS. Retroperitoneal bronchogenic cyst mimicking hydatid liver: a case report. Case Rep Surg 2012; 2012: 312147
- Menke H, Röher HD, Gabbert H, Schweden F. Bronchogenic cyst: a rare cause of aretroperitoneal mass. Eur J Surg 1997; 163(4): 311-4.
- 10. Goh BK, Chan HS, Wong WK. A rare case of "giant" right-sided retroperitoneal bronchogenic cyst. Dig Dis Sci 2004; 49(9): 1491-2.
- 11. Sullivan SM, Okada S, Kudo M, Ebihara Y. A retroperitoneal bronchogenic cyst with malignant change. Pathol Int 1999; 49(4): 338-41.
- 12. Balcı AK, Özalp E, Ayan E, Duran M. Mediasten bronkojenik kisti: olgu sunumu. Turkish J Thorac Cardiovasc Surg 2005: 13(3); 286-9.



OLGU SUNUMU-ÖZET

Turk J Surg 2022; 38 (2): 211-213

Böbrek üstü bezi kistini taklit eden retroperitoneal bronkojenik kistin laparoskopik rezeksiyonu

Mahmut Başoğlu¹, Kağan Karabulut¹, Gökhan Selçuk Özbalcı¹, Nihal Aykun¹, İlkay Çamlıdağ², Bahadır Bülent Güngör¹, Mehmet Kefeli³

- ¹ Ondokuz Mayıs Üniversitesi Tıp Fakültesi, Genel Cerrahi Anabilim Dalı, Samsun, Türkiye
- ² Ondokuz Mayıs Üniversitesi Tıp Fakültesi, Radyoloji Anabilim Dalı, Samsun, Türkiye
- ³ Ondokuz Mayıs Üniversitesi Tıp Fakültesi, Patoloji Anabilim Dalı, Samsun, Türkiye

ÖZET

Retroperitoneal yerleşimli bronkojenik kist nadir görülen bir durumdur. Ön bağırsağın anormal gelişimi sonucunda oluşur. Genellikle posterior mediastende yerleşimli konjenital malformasyondur. Biz bu olgu sunumunda sol böbrek üstü bezi kistine benzeyen retroperitoneal bronkojenik kisti sunduk. Otuz sekiz yasında kadın hasta sol üst kadran ağrısı ile başyurdu. Endokrin değerlendirmesinde böbrek üstü bezi hormon değerleri normal bulundu. Kist laparoskopik olarak çıkarıldı. Histopatolojik inceleme sonucunda bronkojenik kist olarak raporlandı. Bronkojenik kist, retroperitoneal kistlerin ayırıcı tanısında göz önünde bulundurulmalıdır.

Anahtar Kelimeler: Retroperitoneal kistik kütle, bronkojenik kist, böbrek üstü bezi, laparoskopi

DOi: 10.47717/turkjsurg.2022.4033